

Case Report

Orthotopic liver transplantation in an adult with situs inversus: an easy way to fit the liver

Sergio Hoyos;^{1,2} Carlos Guzmán;¹ Gonzalo Correa;^{2,4} Juan Carlos Restrepo;^{2,4} Hernán Franco;³ Andrés Cárdenas^{2,4}

Abstract

Situs inversus (SI) is a rare congenital disorder with a complete mirror image of thoracic and abdominal organs. In adults with SI and decompensated cirrhosis experience with liver transplantation is limited. Orthotopic liver transplantation (OLT) in an adult with cirrhosis using a technique where the recipient liver was placed using a 90-degree rotation of the graft was previously reported by Klintmalm et al, however no other reports using this technique have been described. We report a case of a 41 year-old man with situs inversus and decompensated cirrhosis who successfully underwent OLT using this technique. The donor liver was rotated 90-degrees towards the left and easily fitted into the recipients' fossa with the left lobe pointing toward the left lower quadrant. The patient had an uneventful recovery and has been followed for 21 months without any complications. This technique has the advantage of preventing compromise of the size of the donor liver, permits an easy reconstruction of vascular and biliary tree and in this case was associated with an excellent outcome.

Key words: Liver transplantation, situs inversus, cirrhosis, portal hypertension.

Address for correspondence:
Andrés Cárdenas, MD, MMSc
Division of Gastroenterology and Hepatology.
Hospital Pablo Tobón Uribe
University of Antioquia
Calle 78B No. 69-240.
Medellín, Colombia
Tel: +57-315-415-8023

Fax: +574-311-9656

 $E\text{-}mail: \ a cardena@bidmc.harvard.edu$

Manuscript received and accepted: 16 January, 2006.

Situs inversus (SI) is a congenital disorder characterized by the complete inversion of the abdominal and thoracic viscera. It is a rare condition with an estimated incidence of approximately 1/8000-1/25,000 live births.¹ The underlying etiology has not been completely elucidated but an involvement of chromosomes 10, 13, and 18 involved in lateralization and polarity seem to play an important role.² A common cause of hepatobiliary disease and cirrhosis in patients with SI is biliary atresia, a condition found in 10-20% of children with SI.3-5 In adults with SI, decompensated chronic liver disease other than biliary atresia may require orthotopic liver transplantation (OLT), but experience is limited. Although SI was previously considered a contraindication to OLT due to associated vascular malformations, several reports suggest that OLT can be successfully performed in such patients. 4-17 Nonetheless performing OLT in patients with SI is technically challenging because the graft cannot be easily placed in the left side of the native liver. There are scarce reports of OLT in adults with SI and experience with these patients is limited.^{4,17} A previous report in an adult with decompensated cirrhosis and SI successfully used a technique involving a 90 degree rotation of the graft so it could be placed in the recipients' left upper fossa.¹⁷ We report a case of a 41 year old man with cryptogenic cirrhosis and complete SI with dextrocardia that underwent OLT successfully with a modified technique previously described by Klintmalm et al. 17

Case report

A 41 year old man with a known history of cryptogenic cirrhosis and SI with dextrocardia followed by the Liver Service presented with recurrent episodes of variceal bleeding and large ascites in January of 2004. Given that he had no contraindications, he was listed for liver transplantation with a model for end-stage liver disease (MELD) score of 13 (bilirubin, 1.1 mg/dL; creatinine, 1.4 mg/dL; international normalized ratio, 1.3). Physical examination revealed stigmata of cirrhosis with temporal wasting, palmar erythema, large ascites, splenomegaly, and lower extremity edema. A magnetic resonance imaging study of his abdomen confirmed total SI of all abdominal organs without any significant vascular abnormalities. In addition the liver was small, had findings

¹ Division of Liver Transplantation, Hepatobiliary and Pancreatic

² Hospital Pablo Tobón Uribe and Gastro-Hepatology Group, University of Antioquia.

³ Division of Anesthesiology, Hospital Pablo Tobón Uribe.

⁴ Division of Internal Medicine, Gastroenterology and Hepatology. Hospital Pablo Tobón Uribe and Gastro-Hepatology Group, University of Antioquia.

consistent with cirrhosis without any liver masses and there was evidence of portal hypertension with splenomegaly (*Figure 1*).

The patient underwent an OLT on April 6 of 2004. The donor was a healthy 19 year-old man (76.4 kilograms and 178 cm tall) who had sustained a severe head trauma. Procurement of the donor graft was performed using standard technique with Custodiol solution. A standard incision for OLT was performed in the recipient and complete SI of all organs was confirmed. The cirrhotic liver was found in the left upper quadrant as expected (Figure 2). No other unexpected anatomic abnormalities were found in the abdominal cavity. Large varices, splenomegaly and a prominent splenic vein indicating severe portal hypertension were present. The left and right hepatic arteries were identified and ligated and the hepatic hilium dissected. The liver was dissected from the vena cava and then the portal vein was clamped. Afterwards the hepatic veins were clamped and oversewn and the native liver removed.

During the operation positioning of the graft was best fitted by rotating it 90 degrees to the left, thereby pointing the left lobe towards the left lower quadrant and the right lobe in the recipient hepatic fossa on the left upper quadrant of the abdomen (*Figure 3*) as previously described by Klintmalm et al.¹⁷ The suprahepatic vena cava of the graft was oversewn and the donor infrahepatic vena cava was sewn end-to-side to the recipient vena cava (*Figure 3*). An end-to-end portal vein anastomosis was performed with successful reperfusion of the graft after removal of clamps. A vascular graft using the donor iliac artery was performed

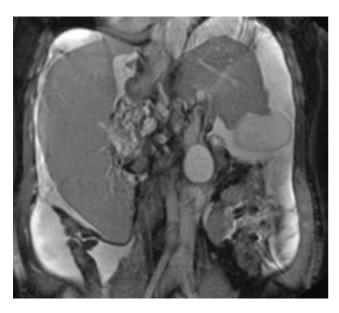

Figure 1. Magnetic resonance imaging of the patient prior to liver transplantation. The image shows SI of abdominal organs without any significant vascular abnormalities. The liver was small and cirrhotic without any liver masses and there was evidence of portal hypertension with splenomegaly.

from the aorta to the donor hepatic artery (Figure 3). A choledo-choledochostomy was not performed because in our experience this type of reconstruction is associated with recurrent parasitic infections and obstruction of the biliary tree in our country, therefore the biliary system was reconstructed by performing a Roux-en-Y hepaticojejunostomy (Figure 3). During the operation, the patient received a total of 8 units of packed red blood cells and 6 units of fresh frozen plasma. The operation was completed in approximately 6 hours without any major complications of bleeding or prolonged ischemia.

The patient had an uneventful recovery and within 2 days was transferred out of the Intensive Care Unit into a regular ward bed where he remained hospitalized for a to-

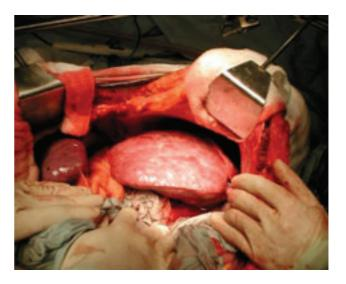

Figure 2. Image of the cirrhotic liver in the left upper quadrant at the time of orthotopic liver transplantation.

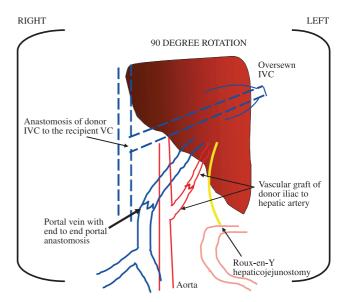

Figure 3. Recipient anatomy following orthotopic liver transplantation. IVC: inferior vena cava, VC: vena cava.

tal of 9 days. After transplantation the patient has remained well and only presented one episode of mild acute rejection 12 months after transplantation successfully treated with oral steroids. He has remained in excellent condition 21 months after transplantation.

Discussion

Although SI was considered to be an absolute contraindication to liver transplantation, experience with OLT and live-donor liver transplantation in patients with SI has significantly evolved over the past 15 years. ⁴⁻¹⁷ In many centers experience with both orthotopic and live-donor liver transplantation in SI has significantly advanced, particularly in children where most cases are associated with biliary atresia. However in adults without biliary atresia experience is still limited. ^{4,17} Nonetheless, case reports not only describe different techniques for OLT, but also for live-donor liver transplantation in adults. ⁴

The technical difficulties in performing OLT in adults with SI not only relate to the reversed orientation of organs and hepatic vessels, but also to a small left upper fossa left behind after removing the native liver. As occurs with non-SI patients whole deceased donor graft placement is preferred and although in some cases it may be difficult it is still technically feasible. The operation described by Klintmalm et al. for adults with SI proposed a technique with common sense: placement of the liver in the empty space. 17 In our opinion this is an easy way to fit the liver in the fossa left behind with several advantages. The first is that the donor liver does not need to be reduced in size; the second is that the end to end anastomoses of the IVC and portal vein to the native vena cava can be easily performed; the third is that the biliary reconstruction can be easily dealt with by either performing a choledo-choledochostomy or by creating a Rouxen-Y hepaticojejunostomy; fourth there no risk of venous outflow obstruction due to kinking of suprahepatic vessels; and finally this technique allows the use of an even large donor liver for a small recipient in most cases. One potential limitation with this technique is the need for an intact vena cava which in many cases of patients with SI can be associated with malformations.

Although Klintmalm's technique is recommended as the procedure of choice in SI,¹⁷ we performed two variations of operation. The first was the construction of a vascular graft between the aorta and the donor hepatic artery using the donor iliac artery. This was done because the common hepatic artery of the donor was felt to be small. This technique avoids tension between the aorta and hepatic artery and has a lesser risk of thrombosis than the use of artificial grafts.¹⁸ The second was the reconstruction of the biliary system with a Roux-en-Y hepaticojejunostomy instead of using a choledo-choledochostomy due to recurrent parasitic infections that commonly occur in our country and can obstruct the biliary tree after OLT.

In conclusion this case demonstrates that OLT in adults with SI is safe and can be successfully performed by rotating the donor liver 90 degrees towards the left and then easily fitted into the recipients' fossa with the left lobe pointing toward the left lower quadrant. There are several technical advantages with this technique and in this case the operation was not associated with any short-term or long-term complications. Therefore we recommend OLT using the 90 degree rotation technique in adult patients with complete SI in need of liver transplantation.

References

- Casey B. Two rights make a wrong: human left-right malformations. Hum Mol Genet 1998; 7(10): 1565.
- Kosaki K, Casey B. Genetics of human left-right axis malformations. Semin Cell Biol 1998; 9: 89.
- Karrer FM, Hall RJ, Lilly JR. Biliary atresia and the polysplenia syndrome. J Pediatr Surg 1991; 26: 524.
- Heimbach JK, Menon KV, Ishitani MB, Nyberg SL, Jankowski CJ, Lindor KD, Rosen CB. Living donor liver transplantation using a right lobe graft in an adult with situs inversus. Liver Transpl 2005; 11: 111.
- Sugawara Y, Makuuchi M, Takayama T, Yoshino H, Mizuta K, Kawarasaki H. Liver transplantation from situs inversus to situs inversus. Liver Transpl 2001; 7: 829.
- 6. Todo S, Hall R, Tzakis A, Starzl TE. Liver transplantation in patients with *situs inversus*. Clin Transplant 1990; 4: 5.
- Kamei H, Kasahara M, Uryuhara K, Kozaki K, Ogawa K, Ogura Y, Fujimoto Y, Takada Y, Tanaka K. Living-donor liver transplantation for situs inversus: 2 case reports. J Pediatr Surg 2005; 40: F35
- Mattei P, Wise B, Schwarz K, Klein A, Colombani PM. Orthotopic liver transplantation in patients with biliary atresia and situs inversus. Pediatr Surg Int 1998; 14: 104.
- 9. Braun F, Rodeck B, Lorf T, Canelo R, Wietzke P, Hartmann H, et al. *Situs inversus* of donor or recipient in liver transplantation. *Transpl Int* 1998; 11: 212.
- Kawamoto S, Strong RW, Lynch SV, Ong TH, Pillay SP, Yamanaka J, Balderson GA. Liver transplantation in the presence of *situs inversus totalis*: application of reduced-size graft. *Liver Transpl Surg* 1995; 1: 23.
- Maggard MA, Goss JA, Swenson KL, McDiarmid SV, Busuttil RW. Liver transplantation in polysplenia syndrome: use of a living-related donor. *Transplantation* 1999; 68: 1206.
- Colomb K, Mizrahi S, Downes T, Hayes DH, Hussey JL, Boudreaux JP. Liver transplantation in patients with *situs inversus*. *Transpl Int* 1993; 6: 158.
- Barone GW, Henry ML, Elkhammas EA, Tesi RJ, Ferguson RM. Orthotopic liver transplantation with abdominal situs inversus and dextrocardia. Am Surg 1992; 58: 651.
- Raynor SC, Wood RP, Spanta AD, Shaw BW Jr. Liver transplantation in a patient with abdominal situs inversus. Transplantation 1988; 45: 661.
- Farmer DG, Shaked A, Olthoff KM, Imagawa DK, Millis JM, Busuttil RW. Evaluation, operative management, and outcome after liver transplantation in children with biliary atresia and situs inversus. Ann Surg 1995; 222: 47.
- Watson CJ, Rasmussen A, Jamieson NV, Friend PJ, Johnston PS, Barnes ND, Calne RY. Liver transplantation in patients with situs inversus. Br J Surg 1995; 82: 242.
- 17. Klintmalm GB, Bell MS, Husberg BS, Holman MJ, Goldstein RM, Ramsay MA, Polter DE. Liver transplant in complete *situs inversus*: a case report. *Surgery* 1993; 114: 102.
- Eghtesad B, Kadry Z, Fung J. Technical considerations in liver transplantation: What a hepatologist needs to know (and every surgeon should practice). *Liver Transpl* 2005; 11: 861.