Approach to Diarrhea in HIV Patients: Narrative Literature Review and Diagnostic Proposal

Sebastián Barrera-Escobar¹ , María Camila Villegas-Marín² , Carolina Lopez-Estrada³ , Iván Mauricio Trompa-Romero⁴

- ¹ Internal Medicine Resident, School of Medicine, Universidad de Antioquia, Medellín, Colombia.
- ² General Practitioner, Fundación Antioqueña de Infectología.
- ³ Resident of Internal Medicine, School of Medicine, Universidad Pontificia Bolivariana, Medellín, Colombia.
- ⁴ Internist specialized in infectious diseases, Hospital Alma Mater de Antioquia, Medellin, Colombia.

ABSTRACT

Diarrhea in patients infected with the human immunodeficiency virus (HIV) represents a challenge for the clinician. Its differential diagnosis includes infectious causes (bacteria, viruses, fungi, and parasites) as well as non-infectious ones. Among the infectious causes are microorganisms that can affect both immunocompetent and immunocompromised hosts, making the differential diagnosis broad. The presentation can be acute or chronic, with the latter having a greater impact on morbidity and quality of life for patients. The diagnostic approach should be sequential, first with non-invasive laboratory methods, progressing to endoscopic studies with biopsy in those individuals for whom reaching a diagnosis is difficult.

ARTICLE INFORMATION

Keywords Diarrhea; Gastrointestinal Diseases; HIV

Received: February 5, 2023 Accepted: August 12, 2023

Correspondence:

Sebastián Barrera-Escobar; sebastian.barrera1@udea.edu.co

How to cite: Barrera-Escobar S, Villegas-Marín MC, Lopez-Estrada C, Trompa-Romero IM. Approach to Diarrhea in HIV Patients: Narrative Literature Review and Diagnostic Proposal. latreia [Internet]. 2025 Jan-Mar;38(1):95-110. https://doi.org/10.17533/udea.iatreia.251



Copyright: © 2025 Universidad de Antioquia.

INFORMACIÓN ARTÍCULO

Palabras clave Diarrea; Enfermedad gastrointestinal; VIH

Recibido: febrero 5 de 2023 Aceptado: agosto 12 de 2023

Correspondencia:

Sebastián Barrera-Escobar; sebastian.barrera1@udea.edu.co

Cómo citar: Barrera-Escobar S, Villegas-Marín MC, Lopez-Estrada C, Trompa-Romero IM. Enfoque de la Diarrea en el paciente VIH: Revisión narrativa de la literatura y propuesta diagnóstica.latreia[Internet].2025Ene-Mar;38(1):95-110. https://doi.org/10.17533/udea.iatreia.251



Copyright: © 2025 Universidad de Antioquia.

Enfoque de la Diarrea en el paciente VIH: Revisión narrativa de la literatura y propuesta diagnóstica

Sebastián Barrera-Escobar¹ , María Camila Villegas-Marín² , Carolina Lopez-Estrada³ , Iván Mauricio Trompa-Romero⁴

- ¹ Residente de Medicina Interna, Facultad de Medicina, Universidad de Antioquia, Medellín, Colombia.
- ² Medica general, Fundación Antioqueña de Infectología, Medellín, Colombia.
- ³ Residente de Medicina Interna, Facultad de Medicina, Universidad Pontificia Bolivariana, Medellín, Colombia.
- ⁴ Médico Internista especialista en Enfermedades Infecciosas, Hospital Alma Mater de Antioquia, Medellín, Colombia.

RESUMEN

La diarrea en el paciente infectado con el virus de la inmunodeficiencia humana (VIH) representa un reto para el clínico, dentro de su diagnóstico diferencial se incluyen causas infecciosas (Bacteria, virus, hongos y parásitos) como no infecciosas; dentro de las causas infecciosas se encuentran microorganismos los cuales pueden afectar a hospederos tanto inmunocompetentes como inmunocomprometidos, por lo que el diagnóstico diferencial es amplio. La presentación puede ser aguda o crónica, siendo esta última la que presenta mayor impacto en la morbilidad y la calidad de vida de los pacientes. El enfoque diagnóstico debe ser secuencial, primero con métodos de laboratorio no invasivos, hasta llegar a estudios endoscópicos con toma de biopsias en aquellas personas en quienes es difícil llegar a un diagnóstico.



INTRODUCTION

Symptomatic diarrheal disease affecting the small intestine and colon remains a frequent clinical manifestation in patients with acquired immunodeficiency syndrome (AIDS). Observational studies in the era of antiretroviral therapy (ART) suggest that approximately 28%–60% of patients present with this clinical symptom per year (1-4), either with episodes of acute infectious diarrhea or as chronic diarrhea leading to malabsorption, weight loss, and nutritional deficit (5). A study conducted in Mexico in a population with AIDS described that the acute presentation of the disease (more than 3 days of symptomatic evolution but less than 21 days) was present in 17% of the patients, while chronic diarrhea (more than 21 days) was present in 36%, with the latter being related to a lower probability of survival at one year (60% vs. 95% for patients with acute presentations of the disease) (6). That retrospective study demonstrates how chronic diarrhea may not only be a marker of advanced immunodeficiency but also of poor prognosis in HIV patients.

A Colombian descriptive study conducted in Antioquia with 192 patients of the HIV care program of the Corporación para Investigaciones Biológicas (CIB, *Biological Research Corporation*) found that 9.3% of them presented with diarrhea, out of which 68.4% were acute presentations (less than 2 weeks); 21.05% were chronic (> 4 weeks); and 10.5% were subacute (between 2 and 4 weeks) (7). It is important to highlight that, in that study, 83.7% of the patients had CD4 T-lymphocyte counts greater than 200.

Another retrospective descriptive study conducted in the city of Medellin included patients hospitalized with a diagnosis of HIV/AIDS between 2007 and 2011, 66.1% of whom had CD4+ T-lymphocyte counts of less than 200 cells/mm³. A total of 50.3% of the patients presented with gastrointestinal symptoms on admission; using microbiological studies and histopathology with special stains, it was possible to identify *Mycobacterium tuberculosis* in 8.4%, *Histoplasma capsulatum* in 3.3%, and *Cryptococcus neoformans* in 1.7% of the patients. However, no definitive etiological diagnosis could be established for about 86.25% of patients (8).

In summary, in patients living with HIV, diarrhea is a frequent and heterogeneous disease, with a varied clinical presentation and a wide variety of etiological agents when it is infectious. However, there are multiple non-infectious causes as well, which implies a challenge for diagnosis and treatment.

With the advent of highly active antiretroviral therapy (HAART), the impact of infectious etiologies has been diminishing in favor of non-infectious causes (3,9). A historical data series of HIV-infected patients in the US with CD4+ lymphocyte counts <200 showed a significant decrease in infectious etiology from 53% to 13% over a 3-year period (1995-97), with a significant increase in non-infectious diarrhea from 32% to 71% (9). Similar data have been observed in other latitudes among patients with successful antiretroviral treatment (10).

Observations made in patients under antiretroviral therapy show that 60% may present diarrhea (11). Clinical trial results suggest that up to 19% of these events could be due to adverse effects of the antiretroviral treatment itself (12).

Given the complexity of the approach in primary care and emergency departments, in this paper we review the effect of diarrhea in the HIV patient, discuss current diagnostic approaches, and present a diagnostic algorithm.

IATREIA

HIV and the gut

To understand the impact of HIV in the gut one must first understand that the vast majority of lymphoid tissue in the human body is found in the gut-associated lymphoid tissue (GALT). It is estimated that T lymphocytes associated with the small intestinal epithelium may account for approximately 60% of the total lymphocyte count (13). From 40% to 70% of the lymphocytes of the gastrointestinal tract express the CCR5 co-receptor (14), and the coexpression of CXCR4 and CCR5 receptors is substantially higher than that expressed by lymphocytes in peripheral blood (15). These characteristics explain why this mucosal compartment is especially permissive to HIV infection.

Because of this, the gastrointestinal tract is a susceptible target organ during all phases of HIV infection. However, the effect on mucosal immunity is most striking during acute infection. The greatest depletion of CD4+ lymphocytes in the lamina propria of the intestinal mucosa can be observed in the first 24 weeks of primary infection (16,17), with preferential targeting of the sub-population of T lymphocytes expressing a TH17 phenotype (which play an important role in the maintenance of the gastrointestinal mucosal epithelial junctions, and their loss may lead to increased microbial translocation from the gastrointestinal lumen to systemic circulation) (18). This loss of lymphocytes is more rapid than that observed in peripheral blood (19).

In addition, despite the use of antiretrovirals, HIV will persist in GALT lymphocytes even after peripheral blood CD4+ lymphocyte counts have recovered (20). This phenomenon, known as viral reservoir, can often be a source of relapses or viral rebounds despite antiretroviral therapy, and, therefore, the development of new drugs targeting these cells is currently a strong focus of research.

ETIOLOGY

The etiology of diarrhea in HIV-infected patients is multicausal, with the causes of this symptom being divided into two broad categories: infectious (Table 1) and non-infectious causes (antire-troviral therapy-induced diarrhea, HIV-associated enteropathy, as well as non-infectious causes of diarrhea in non-HIV patients) (21). Tabla 1. Causas infecciosas de Diarrea en el paciente VIH diagnosticadas mediante colonoscopia o endoscopia.

| Pathogen | Endoscopy / Colonoscopy |
|----------|--|
| Bacteria | Salmonella |
| | E. coli (small intestine) |
| | Clostridioides difficile (Colonoscopy) |
| | Mycobacterium avium complex (small intestine; duodenum) |
| Protozoa | Cryptosporidium (small intestine and colon) |
| | Microsporidium (more frequent in proximal jejunum) |
| | Giardia (small intestine; duodenum and jejunum) |
| | Cyclospora (small intestine) |
| | E. histolytica (large intestine) |
| | Isospora (small intestine) |
| Viruses | Cytomegalovirus (commonly colon) (endoscopy and colonoscopy) |
| | Herpes simplex virus (endoscopy and colonoscopy) |
| Fungi | Histoplasma (most commonly in terminal ileum; may affect any part of the gastrointestinal tract) |

Table 1. Infectious causes of diarrhea diagnosed by colonoscopy or endoscopy in HIV patients

Source: based on (41,48,65)

IATREIA

It is important to note that antiretroviral treatment has resulted in a decrease in the risk of infectious diarrhea (22), and, as a consequence, the non-infectious cause has been more frequent in some studies (9). We highlight antiretroviral treatment as a potential cause of non-infectious diarrhea, especially frequent with the use of protease inhibitors (23) (Table 2).

| | | Incidence of diarrhea | |
|--------------------------|---|-----------------------------------|----------------------------------|
| Group | Antiretroviral drug | Dikman <i>et al.</i> 2015 (21) | Clay, <i>et al</i> . 2014(66) |
| | Tenofovir/Emtricitabine/Efavirenz | N.A. | 9% |
| Single drug regimens | Tenofovir/Emtricitabine/Rilpivirine | N.A. | >10% |
| regimens | Tenofovir/Emtricitabine/Elvitegravir/Cobicistat | N.A. | 12% |
| Nucleoside- | Lamivudine | N.A. | 18% |
| analogue reverse- | Emtricitabine | N.A. | >10% |
| transcriptase | Abacavir | 7% | 7% |
| inhibitors | Tenofovir | 9%–16% | 11% |
| Non-nucleoside | Efavirenz | 3%–14% | 3% |
| reverse transcriptase | Nevirapine | < 1–2% | < 1–2% |
| inhibitors | Rilpivirine | <2% | <2% |
| | Darunavir | 9%–14% | 9% |
| Protease inhibitors | Atazanavir | 2%-3% | 1%–3% |
| | Lopinavir | 7%–28% | 15%–28% |
| | Raltegravir | <1% | <1% |
| Integrase inhibitors | Dolutegravir | 1% | <1% |
| | Elvitegravir | 12% | N.A. |

Table 2. Incidence of diarrhea with different antiretroviral drugs

N.A: Not Applicable. Source: based on (21,66)

For guidance on the possible etiology of diarrhea in people with HIV, knowledge of the CD4+ lymphocyte count is critical, as low lymphocyte counts imply an increased risk for some diseases (Figure 1).

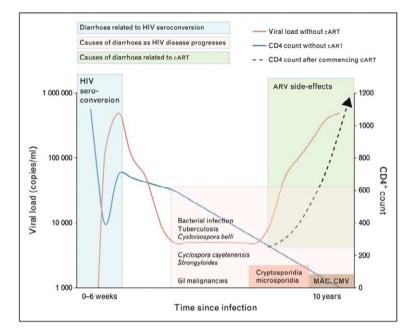

Figure 1. Causes of diarrhea at different stages of HIV disease. GI: Gastrointestinal

Source: taken from (22) with permission of the author

Bacterial infections

HIV-infected patients may present with acute diarrhea due to the same agents that cause enterocolitis in HIV-negative patients; however, they are at increased risk of developing invasive infections, especially with non-typhoidal strains of *Salmonella enterica* (24) and *Campylobacter jejuni* (25,26).

Invasive *Salmonella enterica* infection is considered an AIDS-defining illness. An observational study in New York City found that HIV-positive individuals had a higher frequency of multiple site infections, septicemia, urinary tract infection, and gastroenteritis due to bacterial pathogens (especially *S. enteritidis*) compared to HIV-negative individuals (27). In an observational study in HIV-positive African patients, *Salmonella enterica* bacteremia presented a high mortality rate (47%) and a recurrence rate close to 43%, mainly during the first 23–186 days. No recurrences were observed after 245 days of treatment. These relapses seemed to be more related to a recrudescence of the infection due to possible reservoirs in the host than to reinfections. Multiple relapses were observed in 26% of patients (24).

On the other hand, *Campylobacter jejuni* infections in HIV-positive patients are up to 39 times more common than in HIV-negative patients (25), with a mortality as high as 33% in some series (26).

Other bacterial agents causing diarrhea in HIV-positive individuals include *Escherichia coli, Shi-gella* and *Clostridioides difficile* (22), with the latter being reported as the most frequent agent of bacterial diarrhea in HIV patients in the United States. *Clostridioides* species were found in 54.4% of the samples studied (out of these, 98.5% corresponded to *C. difficile*), followed by *Shigella* (14%) and *Campylobacter* (13.8%) (28).

In turn, *Mycobacterium avium complex* (MAC) infections cause diarrhea in profoundly immunosuppressed patients (CD4+ <50 cells/mm³) (29). Infections by this species complex generally



involve the duodenum, generating mucous nodules and yellowish patches (30). A characteristic of intestinal alteration by *Mycobacterium tuberculosis* is the involvement of the ileocecal valve in 75%–84% of cases (31,32).

Viruses

The usual viral etiologies in a community are the most frequent in people with HIV and acute diarrhea. Common pathogens include adenovirus, coronavirus, herpes simplex virus, rotavirus and norovirus, among others, with the latter being very important due to its frequency as a cause of acute community-acquired gastroenteritis (21).

Cytomegalovirus (CMV) is the most frequently reported viral pathogen in HIV patients with gastrointestinal pathology (29). Although it can affect any segment of the gastrointestinal tract, it usually generates colitis characterized by bleeding, abdominal pain in the upper hemiabdomen, fever and weight loss (33); colonoscopy results show mucosa with erythema in patchy erosions and ulcers (34,35). However, this seems to be a selection bias in patients with advanced HIV who consult emergency departments of tertiary care hospitals.

Parasites

Multiple parasitic infections cause diarrhea in HIV patients, including some that cause diarrhea in HIV-negative patients (*Giardia lamblia, Entamoeba histolytica, Blastocystis hominis, Strongyloides ster-coralis*) and some that are characteristic of HIV infection (*Cryptosporidium parvum, Cyclospora caye-tanensis*) (22). The prevalence of parasitic infections in HIV varies greatly among studies, with values ranging from 17% in France (36) to 33% in Denmark (37) and 82% in Cameroon (38).

The most common cause of chronic, debilitating diarrhea in people with HIV is *C. parvum*, manifesting with profuse watery diarrhea, weight loss, paraumbilical pain, nausea, and vomiting (39), which can lead to malabsortion syndrome, severe dehydration, and fluid and electrolyte imbalances (33,40). Other protozoa that also affect HIV patients are *Cystoisospora*, which characteristically causes the presence of eosinophilia in the hemogram, and *Cyclospora*; these microorganisms affect the small intestine and can generate malabsorptive diarrhea (41).

Fungi

Microsporidia such as *Enterocytozoon bieneusi* and *Encephalitozoon intestinalis* are causes of diarrhea in profoundly immunosuppressed patients, and special trichrome stains and microscopy are required for their diagnosis (42,43). *Cryptococcus* has also been described as a cause of diarrhea with the ability to involve any segment of the intestine (44).

Diarrhea may also be caused by disseminated histoplasmosis. In some observational studies, up to 63% of invasive histoplasmosis present with diarrhea (45) and usually affect the ileocecal region (23).

DIAGNOSIS

For an adequate diagnostic approach to the patient, a complete anamnesis should be performed, taking into account current immunosuppression status, adherence to ART, treatment received,

travel to endemic areas, anal intercourse or recent exposure to antibiotics. The CD4 count (Figure 1), chronicity and severity of diarrhea (Table 3) should be documented. Regarding chronicity, diarrhea is defined as acute if the symptomatic course lasts more than 3 days but less than 21 days, or as chronic if it lasts more than 21 days (5,6)..

| Table 5. classification of diarmea | | | | |
|------------------------------------|--|--|--|--|
| Grade 1 - Mild | Transient or intermittent with less than 3 stools/day | | | |
| Grade 2 - Moderate | Persistent liquid diarrhea or an increase of more than 4–6 stools | | | |
| Grade 3 - Severe | Bloody diarrhea or more than 7 stools/day requiring management with intravenous fluids | | | |
| Grade 4 - Incompatible with life | Incompatible with life due to shock or organ dysfunction | | | |
| | | | | |

Table 3. Classification of diarrhea

Source: own work based on (5)

The classification of severity can be used to define the most appropriate place to treat the patient, the need for additional studies and the need for empirical treatment (23). Most authors recommend stool analysis as the first diagnostic study for patients with diarrhea, since it is simple to perform, inexpensive and non-invasive (46,47). In 50% of the cases in which a microbiological study of stool is performed, it is possible to identify the microorganism responsible for the diarrhea (23).

At least three stool samples should be collected in order to improve the performance of germ detection (23,46-48). A prospective study by Blanshard *et al.* showed that the diagnostic yield of stool cultures increases with the number of samples collected: 18% for a single stool culture and 38.7% for three stool cultures (49).

As in immunocompetent patients, it is suggested that a stool culture be performed in search of *Salmonella, Shigella, Campylobacter and Yersinia* (50). Coproculture of bacterial pathogens is performed on selective agar plates and enrichment broth media, which may vary among laboratories of different institutions. Some microorganisms can be more demanding and difficult to isolate by means of cultures, such as *Campylobacter spp.* and *Shigella spp*; this has led to the use of molecular tests to search for different microorganisms (51).

Opportunistic microorganisms require a concentrated stool sample and the performance of special stains (47). Egg and parasite studies should be requested for evidence of amoebae, *Cyclospora* and schistosomes (50). Additionally, modified Ziehl Neelsen (ZN) staining is used for the detection of *Cryptosporidium spp.*, while microscopy and trichrome staining are used for microsporidia (47). For *Giardia* detection, microscopy diagnosis is performed with a stool concentration method and can be complemented with molecular tests (52). For the detection of *C. difficile*, stool samples are initially tested for the presence of glutamate dehydrogenase (GDH) and toxins A/B, with a sensitivity of 70%–78% (23).

Multiplex polymerase chain reaction (PCR) tests based on nucleic acid amplification technology are now available. These molecular tests can perform a simultaneous analysis of multiple pathogens and can be used when stool culture fails to identify any enteropathogen (53).

The most commonly used molecular test in our context is the FilmArray Gastrointestinal panel (BioFire Diagnostics, Salt Lake City, UT), which is a multiplex real-time PCR for the syndromic

IATREIA Intervisia de Antonuia

diagnosis of infectious gastroenteritis; it can detect 22 pathogens (13 bacteria, 5 viruses and 4 parasites), and it has a sensitivity of >90% and a specificity of >97% for most of the pathogens (54,55).

A retrospective study by Stockman *et al.* with 378 fecal samples analyzed with gastrointestinal FilmArray PCR detected pathogens in 63% of the samples, and standard laboratory tests were positive in 38% of the samples (56). Once all the initial microbiological studies of the stool have been performed, if diarrhea persists and no pathogen isolation has been achieved to explain the persistence, radiological and endoscopic studies should be considered (57).

The guidelines of the American Society for Gastrointestinal Endoscopy (ASGE) on the endoscopic study of diarrhea recommend starting the study with sigmoidoscopy, and, if it is not positive and the suspicion of opportunistic infection continues, upper gastrointestinal endoscopy and colonoscopy should be performed. The upper endoscopy with biopsy of the duodenum should be as distal as possible (third and fourth duodenal portion) to increase the yield of detection of *Microsporidium*, and the colonoscopy should include biopsies of ileum and colon. The diagnostic yield of colonoscopy ranges from 27% to 39%. For isolated cytomegalovirus infection localized in the right colon, it is as high as 29%–39%, which is why total colonoscopy is preferred over sigmoidoscopy (23,58). It should be emphasized that biopsies taken for microbiological studies should be transported in a dry tube or in saline solution (23).

There is no typical endoscopic pattern of opportunistic infection; however, involvement of the right colon with lesions ranging from erythema to ulcers suggests *Salmonella*. Involvement of the cecum and rectosigmoid colon with ulcers and areas of necrosis suggests amoeba infection, while involvement of the left colon with ulcerations suggests CMV infection (46).

A 2005 paper compared endoscopic biopsies with microbiological studies performed on fecal material and found that endoscopic biopsies have a higher yield in people with CD4 counts of <200 cells/mm³ (46). Another study by Wilcox reported opportunistic pathogens found by endoscopic studies in 21 out of 48 patients (44%; confidence interval [CI] 95%: 30%–58%). Biopsy by colonoscopy found the diagnosis in 13 patients, including CMV in 9 of them; most of the time, the diagnosis is made by rectosigmoid biopsy. Biopsy by upper endoscopy diagnosed *Microsporidium* infection in 7 patients; and *Cryptosporidium*, in 2 of them (47).

A prospective study of 79 patients who had undergone upper endoscopy and colonoscopy found infection in 22 of the participants, with a sensitivity of 77% for left colon biopsies (17/22 patients) and 100% for CMV infection. The combination of left and right colon biopsies had a sensitivity of 82% (59,60).

Another paper evaluated the use of capsule endoscopy, reporting small bowel abnormalities in 89% of the patients with diarrhea and CD4 counts of <200 cells/mm³. It was also observed that the region distal to the ligament of Treitz was more commonly involved, with more severe findings such as Kaposi sarcoma, ulcerative jejunitis due to *CMV* infection, jejunum involvement by mycobacteria and *Strongyloides stercoralis* infection (61).

Radiological studies have described that in up to 90% of the cases tuberculosis tends to affect the ileocecal region, with thickening of the ileum and cecum (62). MAC infection presents with jejunum involvement and thickening of folds, and up to 25% of infected patients may have CT scans within normal ranges. Ulcers in the colon, thrombosis due to vasculitis with ischemia and visceral perforation are characteristic findings of CMV infection (22). In Kaposi sarcoma, long, flat or submucosal lesions associated with thickening of folds are found (63). Non-Hodgkin's lymphoma can produce thickening of the terminal ileum, with predisposition to the formation of masses and ulcers, and with extension of the tumor to the mesentery and adjacent ganglia (23,64).



Diagnostic approach

The approach to the HIV-positive patient who presents with diarrhea is a great challenge for the clinician, since within the differential diagnosis we find both infectious causes, such as those we have discussed so far, as well as non-infectious causes (Table 4).

| Table 4. Caus | es of chrome diarrhea |
|-------------------------|------------------------------|
| | Gastric bypass surgery |
| | Rapid emptying syndrome |
| | Chronic pancreatitis |
| | Bacterial overgrowth |
| Malabsorption syndromes | Lactase deficiency |
| | Celiac disease |
| | Tropical sprue |
| | Crohn's disease |
| | Radiation enteritis |
| | Osmotic diarrhea |
| Watory diarrhaa | Alcohol |
| Watery diarrhea | Factitious |
| | Functional watery diarrhea |
| | Hormone-secreting tumors |
| Secretory diarrhea | Systemic mastocytosis |
| | Hairy adenoma |
| | Ulcerative colitis |
| Inflammatory diarrhea | Eosinophilic gastroenteritis |
| initiation y diarried | Food allergy |
| | Microscopic colitis |

Table 4. Causes of chronic diarrhea

Source: adapted from (67)

For an adequate diagnostic approach, the first consideration to take into account is the temporality of the syndromic evolution, since the approach varies depending on whether it is acute (Figure 2) or chronic diarrhea (Figure 3).



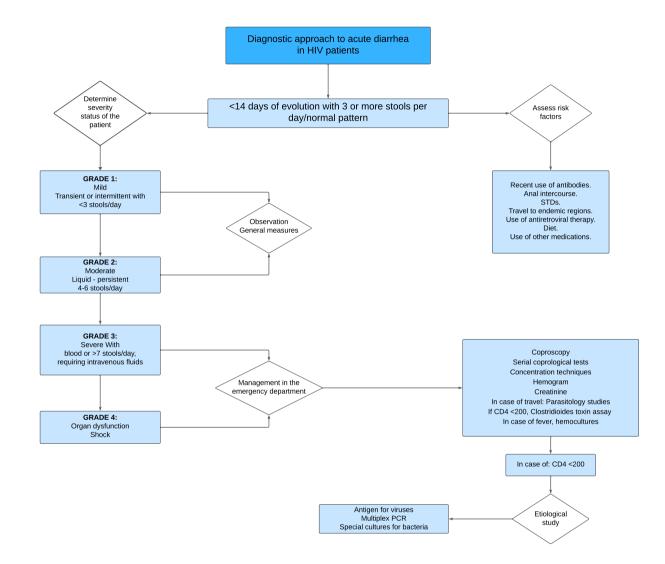

Figure 2. Diagnostic approach to acute diarrhea in HIV patients

Source: Own work



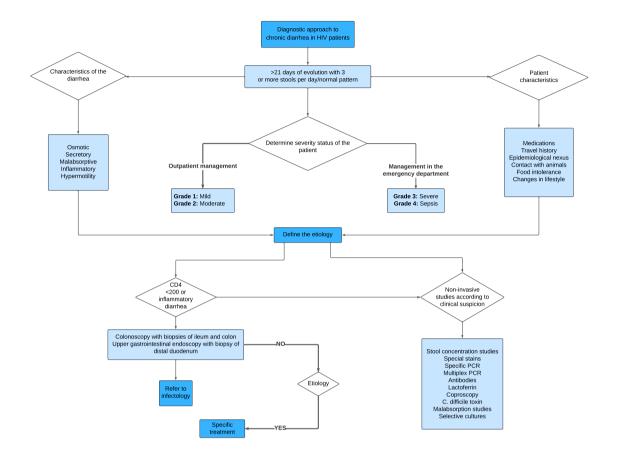

Figure 3. Diagnostic approach to chronic diarrhea in HIV patients

Source: Own work

Once the chronological evolution of the syndrome has been determined, the severity of the clinical presentation must be established, taking into account that grade 1 or 2 diarrhea can be managed at home. If hospital admission is required, the search for the etiologic agent will depend on the scenario, since advanced techniques for etiologic search are not required in the acute scenario, except in patients with less than 200 CD4+T lymphocytes.

In the chronic diarrhea scenario, serial stool culture studies should be requested initially, in addition to other studies to rule out non-infectious causes based on clinical suspicion. In individuals presenting with chronic inflammatory diarrhea, with less than 200 CD4+T lymphocytes, the approach includes endoscopic studies with biopsies of the colon and ileum, in addition to upper gastrointestinal endoscopy seeking biopsies of the duodenum.

If the etiology remains uncertain despite the endoscopic study and the taking of biopsies of the gastrointestinal tract, a drug cause or HIV-associated enteropathy could be considered among the diagnostic options. In any case, if after the initial studies a cause for the diarrhea cannot be identified, an evaluation by a specialist in infectious diseases is a priority.



CONCLUSION

Diarrheal syndrome in HIV patients implies a diagnostic challenge for the clinician considering that there are both infectious and non-infectious causes; among infectious diseases there are both common causes and opportunistic microorganisms. Diagnosis is based on a systematic approach, starting with a thorough medical history to determine acute or chronic diarrhea and then and evaluation of the need for invasive studies for the etiological search.

CONFLICT OF INTEREST

None to declare.

REFERENCES

- Harding R, Lampe FC, Norwood S, Date HL, Clucas C, Fisher M, et al. Symptoms are highly prevalent among HIV outpatients and associated with poor adherence and unprotected sexual intercourse. Sex Transm Infect [Internet]. 2010 Dec;86(7):520-4. https://doi.org/10.1136/sti.2009.038505
- Tramarin A, Parise N, Campostrini S, Yin DD, Postma MJ, Lyu R, et al. Association between diarrhea and quality of life in HIV-infected patients receiving highly active antiretroviral therapy. Qual Life Research [Internet]. 2004;13:243-50. https://doi.org/10.1023/B:QURE.0000015282.24774.36
- 3. Siddiqui U, Bini EJ, Chandarana K, Leong J, Ramsetty S, Schiliro D, et al. Prevalence and impact of diarrhea on health-related quality of life in HIV-infected patients in the era of highly active antiretroviral therapy. J Clin Gastroenterol [Internet]. 2007;41(5):484-90. https://doi.org/10.1097/01.mcg.0000225694.46874.fc
- Zingmond DS, Kilbourne AM, Justice AC, Wenger NS, Rodriguez-Barradas M, Rabeneck L, et al. Differences in symptom expression in older HIV-positive patients: The Veterans Aging Cohort 3 Site Study and HIV Cost and Service Utilization Study experience. J Acquir Immune Defic Syndr [Internet]. 2003 Jun;33(Suppl 2):S84-92. https://doi.org/10.1097/00126334-200306012-00005
- 5. Logan C, Beadsworth MBJ, Beeching NJ. HIV and diarrhoea: What is new? Curr Opin Infect Dis [Internet]. 2016;29(5):486-94. https://doi.org/10.1097/QCO.00000000000305
- 6. Sánchez-Mejorada G, Ponce-de-León S. Clinical patterns of diarrhea in AIDS: etiology and prognosis. Rev Invest Clin [Internet]. 1994;46(3):187-96. Available From: https://pubmed.ncbi.nlm.nih.gov/7973141/
- Botero-Garcés J, Villegas-Arbeláez E, Giraldo S, Urán-Velásquez J, Arias-Agudelo L, Alzate-Ángel JC, et al. Prevalence of intestinal parasites in a cohort of HIV-infected patients from Antioquia province, Colombia. Biomedica [Internet]. 2021;41(Suppl 2):1-33. https://doi.org/10.7705/biomedica.5992
- 8. Montúfar-Andrade F, Quiroga A, Builes C, Saldarriaga C, Aguilar C, Mesa M, et al. Epidemiología de la infección por el virus de inmunodeficiencia humana en pacientes hospitalizados en una institución de alta complejidad y enseñanza universitaria en Medellín, Colombia. Infectio [Internet]. 2016;20(1):9-16. https://doi.org/10.1016/j.infect.2015.05.004
- Call SA, Heudebert G, Saag M, Wilcox CM. The changing etiology of chronic diarrhea in HIV-infected patients with CD4 cell counts less than 200 cells/mm3. Am J Gastroenterol [Internet]. 2000;95(11):3142-6. https://doi.org/10.1016/S0002-9270(00)02078-5
- Rodirgues-Bachur TP, Vale JM, Branco-Côelho IC, Sales-de-Queiroz TRBS, de Souza-Chaves C. Enteric parasitic infections in HIV/AIDS patients before and after the highly active antiretroviral therapy. Braz J Infect Dis [Internet]. 2008;12(2):115-22. https://doi.org/10.1590/S1413-86702008000200004
- 11. daCosta-DiBonaventura M, Gupta S, Cho M, Mrus J. The association of HIV/AIDS treatment side effects with health status, work productivity, and resource use. AIDS Care [Internet]. 2012;24(6):744-55. https://doi.org/10.1080/09540121.2011.630363
- 12. Hill A, Balkin A. Risk factors for gastrointestinal adverse events in HIV treated and untreated patients. AIDS Rev [Internet]. 2009;11(1):30-8. Available From: https://www.medscape.com/viewarticle/703707?form=fpf

IATRESIda de Antiquia

- 13. Guy-Grand D, Vassalli P. Gut intraepithelial T lymphocytes. Curr Opin Immunol [Internet]. 1993 Apr;5(2):247-52. https://doi.org/10.1016/0952-7915(93)90012-H
- 14. Mehandru S. The Gastrointestinal Tract in HIV-1 Infection: Questions, Answers, and More Questions! PRN Notebook [Internet]. 2007;12(Figure 1):88-98. Available From: https://www.prn.org/images/pdfs/267_mehandru_saurabh.pdf
- Poles MA, Elliott J, Taing P, Anton PA, Chen IS. A preponderance of CCR5(+) CXCR4(+) mononuclear cells enhances gastrointestinal mucosal susceptibility to human immunodeficiency virus type 1 infection. J Virol [Internet]. 2001 Sep;75(18):8390-9. https://doi.org/10.1128/JVI.75.18.8390-8399.2001
- Mehandru S, Poles MA, Tenner-Racz K, Horowitz A, Hurley A, Hogan C, et al. Primary HIV-1 infection is associated with preferential depletion of CD4+ T lymphocytes from effector sites in the gastrointestinal tract. J Exp Med [Internet]. 2004 Sep;200(6):761-70. https://doi.org/10.1084/jem.20041196
- Mehandru S, Poles MA, Tenner-Racz K, Manuelli V, Jean-Pierre P, Lopez P, et al. Mechanisms of gastrointestinal CD4+ T-cell depletion during acute and early human immunodeficiency virus type 1 infection. J Virol [Internet]. 2007 Jan;81(2):599-612. https://doi.org/10.1128/JVI.01739-06
- George MD, Asmuth DM. Mucosal immunity in HIV infection: what can be done to restore gastrointestinal-associated lymphoid tissue function? Curr Opin Infect Dis [Internet]. 2014 Jun;27(3):275-81. https://doi.org/10.1097/QCO.00000000000059
- 19. Tincati C, Douek DC, Marchetti G. Gut barrier structure, mucosal immunity and intestinal microbiota in the pathogenesis and treatment of HIV infection. AIDS Res Ther [Internet]. 2016;13:19. https://doi.org/10.1186/s12981-016-0103-1
- Chun TW, Nickle DC, Justement JS, Meyers JH, Roby G, Hallahan CW, et al. Persistence of HIV in gut-associated lymphoid tissue despite long-term antiretroviral therapy. J Infect Dis [Internet]. 2008 Mar;197(5):714-20. https://doi.org/10.1086/527324
- 21. Dikman AE, Schonfeld E, Srisarajivakul NC, Poles MA. Human Immunodeficiency Virus-Associated Diarrhea: Still an Issue in the Era of Antiretroviral Therapy. Dig Dis Sci [Internet]. 2015 Aug 23;60(8):2236-45. https://doi.org/10.1007/s10620-015-3615-y
- 22. Feasey NA, Healey P, Gordon MA. The aetiology, investigation and management of diarrhoea in the HIV-positive patient. Aliment Pharmacol Ther [Internet]. 2011 Sep;34(6):587-603. https://doi.org/10.1111/j.1365-2036.2011.04781.x
- 23. Gomez-Venegas AA, Moreno-Castaño LA, Roa-Chaparro JA. Enfoque de la diarrea en pacientes infectados con VIH. Rev Colomb Gastroenterol [Internet]. 2018;33(2):150. https://doi.org/10.22516/25007440.192
- 24. Gordon MA, Banda HT, Gondwe M, Gordon SB, Boeree MJ, Walsh AL, et al. Non-typhoidal salmonella bacteraemia among HIV-infected Malawian adults: high mortality and frequent recrudescence. AIDS [Internet]. 2002 Aug;16(12):1633-41. https://doi.org/10.1097/00002030-200208160-00009
- 25. Sorvillo FJ, Lieb LE, Waterman SH. Incidence of campylobacteriosis among patients with AIDS in Los Angeles County. J Acquir Immune Defic Syndr (1988) [Internet]. 1991;4(6):598-602. Available From: https://pubmed.ncbi.nlm.nih.gov/2023099/
- 26. Tee W, Mijch A. Campylobacter jejuni bacteremia in human immunodeficiency virus (HIV)-infected and non-HIV-infected patients: comparison of clinical features and review. Clin Infect Dis [Internet]. 1998 Jan;26(1):91-6. https://doi.org/10.1086/516263
- Gruenewald R, Blum S, Chan J. Relationship between human immunodeficiency virus infection and salmonellosis in 20- to 59-year-old residents of New York City. Clin Infect Dis [Internet]. 1994 Mar;18(3):358-63. https://doi.org/10.1093/clinids/18.3.358
- 28. Sanchez TH, Brooks JT, Sullivan PS, Juhasz M, Mintz E, Dworkin MS, et al. Bacterial diarrhea in persons with HIV infection, United States, 1992-2002. Clin Infect Dis [Internet]. 2005 Dec;41(11):1621-7. https://doi.org/10.1086/498027
- 29. Cello JP, Day LW. Idiopathic AIDS enteropathy and treatment of gastrointestinal opportunistic pathogens. Gastroenterology [Internet]. 2009 May;136(6):1952-65. https://doi.org/10.1053/j.gastro.2008.12.073
- 30. Bhaijee F, Subramony C, Tang SJ, Pepper DJ. Human immunodeficiency virus-associated gastrointestinal disease: common endoscopic biopsy diagnoses. Patholog Res Int [Internet]. 2011 Apr;2011:247923. https://doi.org/10.4061/2011/247923

IAT REVISED MEdica

- 31. Patel B, Yagnik VD. Clinical and laboratory features of intestinal tuberculosis. Clin Exp Gastroenterol [Internet]. 2018;11:97-103. https://doi.org/10.2147/CEG.S154235
- 32. Horvath KD, Whelan RL. Intestinal tuberculosis: return of an old disease. Am J Gastroenterol [Internet]. 1998 May;93(5):692-6. https://doi.org/10.1111/j.1572-0241.1998.207_a.x
- 33. Lew EA, Poles MA, Dieterich DT. Diarrheal diseases associated with HIV infection. Gastroenterol Clin North Am [Internet]. 1997 Jun;26(2):259-90. https://doi.org/10.1016/S0889-8553(05)70295-8
- 34. Ljungman P, Griffiths P, Paya C. Definitions of cytomegalovirus infection and disease in transplant recipients. Clin Infect Dis [Internet]. 2002 Apr;34(8):1094-7. https://doi.org/10.1086/339329
- 35. Lawlor G, Moss AC. Cytomegalovirus in inflammatory bowel disease: pathogen or innocent bystander? Inflamm Bowel Dis [Internet]. 2010 Sep;16(9):1620-7. https://doi.org/10.1002/ibd.21275
- 36. Pavie J, Menotti J, Porcher R, Donay JL, Gallien S, Sarfati C, et al. Prevalence of opportunistic intestinal parasitic infections among HIV-infected patients with low CD4 cells counts in France in the combination antiretroviral therapy era. Int J Infect Dis [Internet]. 2012;16(9):677-9. https://doi.org/10.1016/j.ijid.2012.05.1022
- Stensvold CR, Nielsen SD, Badsberg JH, Engberg J, Friis-Møller N, Nielsen SS, et al. The prevalence and clinical significance of intestinal parasites in HIV-infected patients in Denmark. Scand J Infect Dis [Internet]. 2011 Feb;43(2):129-35. https://doi.org/10.3109/00365548.2010.524659
- Nsagha DS, Njunda AL, Assob NJC, Ayima CW, Tanue EA, Kibu OD, et al. Intestinal parasitic infections in relation to CD4(+) T cell counts and diarrhea in HIV/AIDS patients with or without antiretroviral therapy in Cameroon. BMC Infect Dis [Internet]. 2016 Jan;16:9. https://doi.org/10.1186/s12879-016-1337-1
- 39. Zacharof AK. AIDS-related diarrhea-pathogenesis, evaluation and treatment. Ann Gastroenterol [Internet]. 2001;14(1):22-6. Available From: https://www.researchgate.net/publication/266471443_AIDS-Related_ diarrhea_pathogenesis_evaluation_and_treatment
- 40. Bouzid M, Hunter PR, Chalmers RM, Tyler KM. Cryptosporidium pathogenicity and virulence. Clin Microbiol Rev [Internet]. 2013;26(1):115-34. https://doi.org/10.1128/CMR.00076-12
- 41. Baptista-Rossit AR, Musa-Gonçalves AC, Franco C, Dantas-Machado RL. Etiological agents of diarrhea in patients infected by the human immunodeficiency virus-1: a review. Rev Inst Med Trop Sao Paulo [Internet]. 2009;51(2):59-65. https://doi.org/10.1590/S0036-46652009000200001
- 42. Field AS, Milner DAJ. Intestinal microsporidiosis. Clin Lab Med [Internet]. 2015 Jun;35(2):445-59. https://doi.org/10.1016/j.cll.2015.02.011
- 43. Didier ES, Weiss LM. Microsporidiosis: not just in AIDS patients. Curr Opin Infect Dis [Internet]. 2011 Oct;24(5):490-5. https://doi.org/10.1097/QCO.0b013e32834aa152
- 44. Li J, Wang N, Hong Q, Bai C, Hu B, Tan Y. Duodenal cryptococcus infection in an AIDS patient: retrospective clinical analysis. Eur J Gastroenterol Hepatol [Internet]. 2015 Mar;27(3):226-9. https://doi.org/10.1097/MEG.0000000000289
- 45. Putot A, Perrin S, Jolivet A, Vantilcke V. HIV-associated disseminated histoplasmosis in western French Guiana, 2002-2012. Mycoses [Internet]. 2015 Mar;58(3):160-6. https://doi.org/10.1111/myc.12293
- 46. Cohen J, West AB, Bini EJ. Infectious diarrhea in human inmunodeficiency virus. Gastroenterol Clin North Am [Internet]. 2001;30(3):637-64. https://doi.org/10.1016/S0889-8553(05)70203-X
- 47. Crotty B, Smallwood RA. Investigating diarrhea in patients with acquired immunodeficiency syndrome. Gastroenterology [Internet]. 1996;110(1):296-8. https://doi.org/10.1053/gast.1996.v110.agast960296
- 48. Mönkemüller KE, Wilcox M. Investigation of diarrhea in AIDS. Can J Gastroenterol [Internet]. 2000;14:933-40. https://doi.org/10.1155/2000/610878
- 49. Blanshard C, Francis N, Gazzard G. Investigation of chronic diarrhoea in acquired immunodeficiency syndrome. A prospective study of 155 patients. Gut [Internet]. 1996;39:824-32. https://doi.org/10.1136/gut.39.6.824
- 50. Pariente A. Diarrea aguda: del síntoma al diagnóstico. EMC Trat Med [Internet]. 2011 Jan;15(4):1-4. https://doi.org/10.1016/S1636-5410(11)71122-9

IATRESidad de Anticoula

- 51. Eckbo EJ, Yansouni CP, Pernica JM, Goldfarb DM. New Tools to Test Stool: Managing Travelers' Diarrhea in the Era of Molecular Diagnostics. Infect Dis Clin North Am [Internet]. 2019 Mar 1;33(1):197-212. https://doi.org/10.1016/j.idc.2018.10.012
- 52. Hooshyar H, Rostamkhani P, Arbabi M, Delavari M. Giardia lamblia infection: review of current diagnostic strategies. Gastroenterol Hepatol Bed Bench [Internet]. 2019;12(1):3-12. Available From: https://www.ncbi.nlm.nih.gov/pmc/articles/PMC6441489/
- 53. Teh R, Tee WD, Tan E, Fan K, Koh CJ, Tambyah PA, et al. Review of the role of gastrointestinal multiplex polymerase chain reaction in the management of diarrheal illness. J Gastroenterol Hepatol (Australia). 2021 Dec 1;36(12):3286-97. https://doi.org/10.1111/jgh.15581
- 54. Buss SN, Leber A, Chapin K, Fey PD, Bankowski MJ, Jones MK, et al. Multicenter evaluation of the BioFire FilmArray gastrointestinal panel for etiologic diagnosis of infectious gastroenteritis. J Clin Microbiol [Internet]. 2015 Mar 1;53(3):915-25. https://doi.org/10.1128/JCM.02674-14
- 55. Khare R, Espy MJ, Cebelinski E, Boxrud D, Sloan LM, Cunningham SA, et al. Comparative evaluation of two commercial multiplex panels for detection of gastrointestinal pathogens by use of clinical stool specimens. J Clin Microbiol [Internet]. 2014 Oct 1;52(10):3667-73. https://doi.org/10.1128/JCM.01637-14
- 56. Stockmann C, Rogatcheva M, Harrel B, Vaughn M, Crisp R, Poritz M, et al. How well does physician selection of microbiologic tests identify Clostridium difficile and other pathogens in paediatric diarrhoea? Insights using multiplex PCR-based detection. Clin Microbiol Infec [Internet]. 2015 Feb 1;21(2):179.e9-179.e15. https://doi.org/10.1016/j.cmi.2014.07.011
- 57. MacArthur RD. Management of Noninfectious Diarrhea Associated With HIV and Highly Active Antiretroviral Therapy. Am J Manag Care [Internet]. 2013;19(Suppl 12):238-45. Available from: https://www.ajmc.com/view/a472_sep13_macarthur_s238
- 58. Bini EJ, Cohen J. Diagnostic yield and cost-effectiveness of endoscopy in chronic human immunodeficiency virus-related diarrhea. Gastrointest Endosc [Internet]1998;48(4):354-61. https://doi.org/10.1016/S0016-5107(98)70003-3
- 59. Wei SC, Hung CC, Chen MY, Wang CYC, Chuang CJ, Wong JM. Endoscopy in acquired inmunodeficiency syndrome patients with diarrhea and negative stool studies. Gastrointest Endosc [Internet]. 2000;51(4):427-32. https://doi.org/10.1016/S0016-5107(00)70443-3
- 60. Kearney DJ, Steuerwald M, Koch J, Cello JP. A Prospective Study of Endoscopy in HIV-Associated Diarrhea. Am J Gastroenterol [Internet]. 1999;94(3):596-602. https://doi.org/10.1111/j.1572-0241.1999.00920.x
- 61. Oette M, Stalzer A, Göbels K, Wetstein M, Sagir A, Feldt T, et al. Wireless capsule endoscopy for the detection of small bowell diseases in HIV-1- infected patients. Eur J Med Res [Internet]. 2009;14:191-4. https://doi.org/10.1186/2047-783X-14-5-191
- 62. Burrill J, Williams CJ, Bain G, Conder G, Hine AL, Misra RR. Tuberculosis: A radiologic review. Radiographics [Internet]. 2007 Sep;27(5):1255-73. https://doi.org/10.1148/rg.275065176
- 63. Restrepo CS, Martínez S, Lemos JA, Carrillo JA, Lemos DF, Ojeda P, et al. Imaging manifestations of Kaposi sarcoma. Radiographics [Internet]. 2006;26(4):1169-85. https://doi.org/10.1148/rg.264055129
- 64. Ghai S, Pattison J, Ghai S, O'Malley ME, Khalili K, Stephens M. Primary gastrointestinal lymphoma: Spectrum of imaging findings with pathologic correlation. Radiographics [Internet]. 2007 Sep;27(5):1371-88. https://doi.org/10.1148/rg.275065151
- 65. Haines CF, Moore RD, Bartlett JG, Sears CL, Cosgrove SE, Carroll K, et al. Clostridium difficile in a HIV-infected cohort: incidence, risk factors, and clinical outcomes. AIDS [Internet]. 2013 Nov;27(17):2799-807. https://doi.org/10.1097/01.aids.0000432450.37863.e9
- Clay PG, Crutchley RD. Noninfectious Diarrhea in HIV Seropositive Individuals: a Review of Prevalence Rates, Etiology, and Management in the Era of Combination Antiretroviral Therapy. Infect Dis Ther [Internet]. 2014 Dec;3(2):103-22. https://doi.org/10.1007/s40121-014-0047-5
- 67. Semrad CE. Aproximación al paciente con diarrea y malabsorción. In: Goldman L, Schafer AI, editors. Cecil y Goldman Tratado de Medicina Interna [Internet]. 26th ed. Elsevier España; 2021. p. 883-900.